GARLAPATI ACHAIAH 16/11/2022 11:05:00

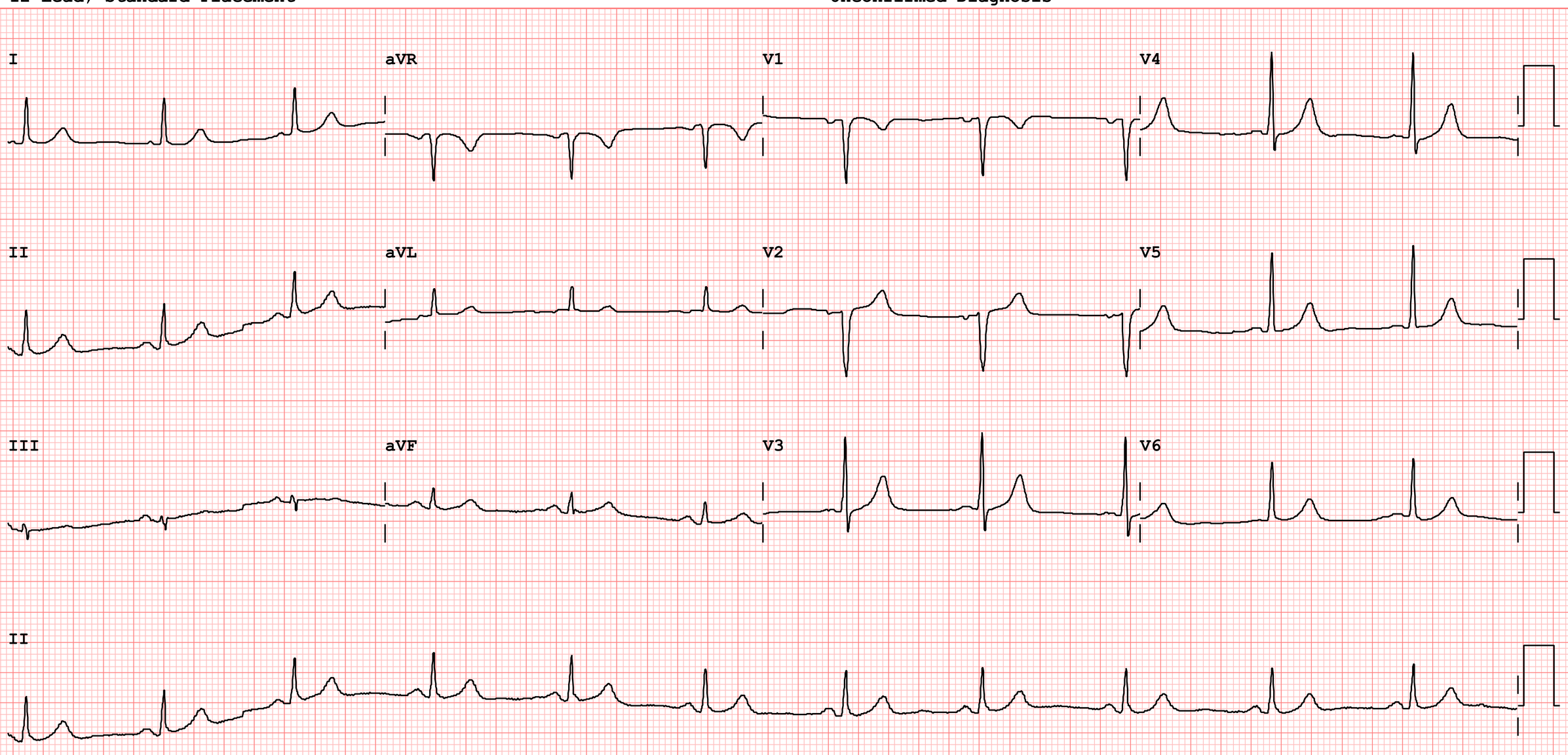
62 Years Male SRINIVASA HEART CENTRE,HNK,WGL.

Rate	65
RR	923
PR	146
QRSD	76
QT	373
QTcB	388
QTcF	383
--AXIS--	
P	75
QRS	30
T	41

. SINUS RHYTHM.....normal P axis, V-rate 50- 99
. ANTEROSEPTAL INFARCT, OLD.....Q >40mS, V1-V2
. BASELINE WANDER IN LEAD(S) III

- ABNORMAL ECG -

12 Lead; Standard Placement Unconfirmed Diagnosis



Device: Speed: 25 mm/sec Limb: 10 mm/mV Chest: 10.0 mm/mV F 60~ 0.15-150 Hz 100B CL P?